

Breast US Technologist Worksheet

St Vincents Riverside Southside Clay St Johns **Optimal** Forbes Southside Clay

Patient Name:

MMI:

Age:

History/Symptoms:

Diagnostic Workup

Focal Breast Pain

Nipple Discharge

Skin Retraction

Personal Hx of Breast Ca

Palpable Abnormality

Nipple Inversion

Skin Thickening

Family Hx of Breast Ca



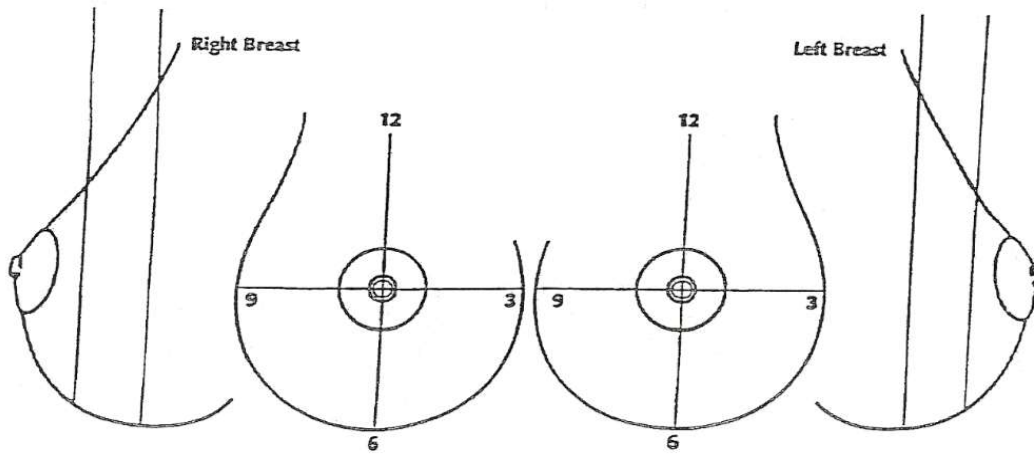

RIGHT BREAST/AXILLA

LEFT BREAST/AXILLA

Sonographer's Impression:

Sonographer's Name, Date & Time:

Images

Not Intended for Treatment Planning

MI-0648
(Revised 9/2024)

Tech Wrksht - "Breast US Chrtform"