#### **GUIDELINES**

# <sup>131</sup>I/<sup>123</sup>I-Metaiodobenzylguanidine (mIBG) scintigraphy: procedure guidelines for tumour imaging

Emilio Bombardieri • Francesco Giammarile • Cumali Aktolun • Richard P. Baum • Angelika Bischof Delaloye • Lorenzo Maffioli • Roy Moncayo • Luc Mortelmans • Giovanna Pepe • Sven N. Reske • Maria R. Castellani • Arturo Chiti

Published online: 20 July 2010

© EANM 2010

**Abstract** The aim of this document is to provide general information about mIBG scintigraphy in cancer patients. The guidelines describe the mIBG scintigraphy protocol currently used in clinical routine, but do not include all

existing procedures for neuroendocrine tumours. The guidelines should therefore not be taken as exclusive of other nuclear medicine modalities that can be used to obtain comparable results. It is important to remember that the

The European Association has written and approved guidelines to promote the use of nuclear medicine procedures with high quality. These general recommendations cannot be applied to all patients in all practice settings. The guidelines should not be deemed inclusive of all proper procedures and exclusive of other procedures reasonably directed to obtaining the same results. The spectrum of patients seen in a specialized practice setting may be different than the spectrum usually seen in a more general setting. The appropriateness of a procedure will depend in part on the prevalence of disease in the patient population. In addition, resources available for patient care may vary greatly from one European country or one medical facility to another. For these reasons, guidelines cannot be rigidly applied. These guidelines summarize the views of the Oncology Committee of the EANM and reflect recommendations for which the EANM cannot be held responsible. The recommendations should be taken in the context of good practice of nuclear medicine and do not substitute for national and international legal or regulatory provisions. The guidelines have been reviewed by the EANM Dosimetry Committee, Paediatrics Committee, Physics Committee and Radiopharmacy Committee. The guidelines have been brought to the attention of the National Societies of Nuclear Medicine.

E. Bombardieri · M. R. Castellani Fondazione IRCCS Istituto Nazionale dei Tumori, Milano, Italy

F. Giammarile Médecine nucléaire, CHLS, Hospices Civils de Lyon, and Faculté de Médecine, Lyon, France

C. Aktolun Tiro-Center Tiroid Merkezi, Istanbul, Turkey

R. P. Baum PET Center, Bad Berka, Germany

A. Bischof Delaloye CHUV, Lausanne, Switzerland L. Maffioli Ospedale Legnano, Milan, Italy

R. Moncayo University of Innsbruck, Innsbruck, Austria

L. Mortelmans University UZ Gasthuisberg, Louvain, Belgium

G. Pepe·A. Chiti (⊠)
Istituto Clinico Humanitas,
Rozzano (MI), Italy
e-mail: arturo.chiti@humanitas.it

S. N. Reske University of Ulm, Ulm, Germany



resources and facilities available for patient care may vary from one country to another and from one medical institution to another. The present guidelines have been prepared for nuclear medicine physicians and intend to offer assistance in optimizing the diagnostic information that can currently be obtained from mIBG scintigraphy. The corresponding guidelines of the Society of Nuclear Medicine (SNM) and the Dosimetry, Therapy and Paediatric Committee of the EANM have been taken into consideration, and partially integrated into this text. The same has been done with the most relevant literature on this topic, and the final result has been discussed within a group of distinguished experts.

**Keywords** <sup>131</sup>I/<sup>123</sup>I-mIBG scintigraphy · Tumour imaging · Procedure guidelines · Indications

# **Background**

abundance) with a physical half-life of 8.04 days. It also emits beta particles with maximum and mean energies of 0.61 MeV and 0.192 MeV, respectively. 123 I is a gamma-emitting radionuclide with a physical half-life of 13.13 hours. The principal gamma photon is emitted at 159 keV (83% abundance). Metaiodobenzylguanidine (mIBG) or Iobenguane, a combination of an iodinated benzyl and a guanidine group, was developed in the early 1980s to visualize tumours of the adrenal medulla [1]. mIBG enters neuroendocrine cells by an active uptake mechanism via the epipherine transporter and is stored in the neurosecretory granules, resulting in a specific concentration in contrast to cells of other tissues.

mIBG scintigraphy is used to image tumours of neuroendocrine origin, particularly those of the neuroectodermal (sympathoadrenal) system (phaeochromocytomas, paragangliomas and neuroblastomas) [2], although other neuroendocrine tumours (e.g. carcinoids, medullary thyroid carcinoma.) [3, 4] can also be visualized. In addition, mIBG can be employed to study disorders of sympathetic innervation, for example, in ischaemic and nonischaemic cardiomyopathy as well as in the differentiation between idiopathic Parkinson's syndrome and multisystem atrophy.

mIBG can be labelled with either <sup>131</sup>I or <sup>123</sup>I. The 159 keV gamma energy of <sup>123</sup>I is more suitable for imaging (especially when using SPECT) than the 360 keV photons of <sup>131</sup>I, and the difference in terms of radiation burden permits higher activities of <sup>123</sup>I-mIBG to be injected. Furthermore, results with <sup>123</sup>I-mIBG are usually available within 24 hours, whereas with <sup>131</sup>I-mIBG delayed images

may be required for optimal target to background ratios [5]. Theoretical considerations and clinical experience indicate that the <sup>123</sup>I-labelled agent is to be considered the radiopharmaceutical of choice as it has a more favourable dosimetry and provides better image quality allowing accurate anatomical localization by the use of SPECT/CT hybrid systems. Nonetheless, <sup>131</sup>I-mIBG is widely employed for most routine applications mainly in adult patients because of its ready availability and the possibility of obtaining delayed scans. Furthermore, <sup>131</sup>I-mIBG may be preferred when estimation of tumour uptake and retention measurement are required for mIBG therapy planning.

#### Clinical indications

# Oncological indications

- 1. Detection, localization, staging and follow-up of neuroendocrine tumours and their metastases, in particular [6–8]:
  - phaeochromocytomas
  - neuroblastomas
  - ganglioneuroblastomas
  - ganglioneuromas
  - paragangliomas
  - · carcinoid tumours
  - medullary thyroid carcinomas
  - · Merkel cell tumours
  - MEN2 syndromes
- 2. Study of tumour uptake and residence time in order to decide and plan a treatment with high activities of radiolabelled mIBG. In this case the dosimetric evaluation should be individual and not based on the ICRP tables; that have only an indicative value limited to diagnostic procedures [9–11].
- 3. Evaluation of tumour response to therapy by measuring the intensity of mIBG uptake and the number of focal mIBG uptake sites [12, 13].
- 4. Confirmation of suspected tumours derived from neuroendocrine tissue.

# Other (non-oncological) indications

Functional studies of the adrenal medulla (hyperplasia), sympathetic innervation of the myocardium, salivary glands and lungs, movement disorders [14].



#### **Precautions**

#### Pregnancy

In the case of a diagnostic procedure in a patient who is known or suspected to be pregnant, a clinical decision is necessary to consider the benefits against the possible harm of carrying out any procedure.

#### Breastfeeding

- When <sup>123</sup>I-mIBG is used, breastfeeding should be discontinued at least 48 h after injection.
- When <sup>131</sup>I-mIBG is used, breastfeeding should be terminated.

### Withdrawal of drugs

The effects of the necessary withdrawal of drugs interfering with mIBG scintigraphy and their replacement should be evaluated in discussion with the referring physician.

#### Thyroid blockade

Thyroid uptake of free iodide is prevented using stable iodine administered orally. Doses in adults are shown in Table 1; doses in children should be reduced according to EANM Paediatric Committee guidelines.

The treatment should begin 1 day before the planned mIBG administration and continue for 1–2 days for <sup>123</sup>I-mIBG or 2–3 days for <sup>131</sup>I-mIBG.

Potassium perchlorate is generally used the day of the injection, in emergencies, or in patients who are allergic to iodine.

#### **Drug** interactions

Many classes of drugs are known (or may be expected) to interfere with the uptake and/or vesicular storage of mIBG. Table 2 includes some of the most important medications that may affect the results of mIBG scintigraphy [15, 16].

Table 1 Thyroid blockade in adults

Compound	Formulation	Daily dose
Potassium iodate	Capsules	170 mg
Potassium iodide	Capsules	130 mg
Lugol's 1%	Solution	1 drop/kg to a maximum of 40 drops (20 drops twice a day)
Potassium perchlorate	Capsules	400 mg

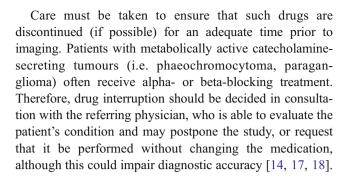

# Patient preparation including children

Patients are encouraged to drink lots of fluids to facilitate excretion of the radiopharmaceutical. As discussed above, it is important that patients, when possible and with the supervision of the referring physician, discontinue all medicaments that could interfere with tumour uptake of radiolabelled mIBG. It is possible that some foods containing vanillin and catecholamine-like compounds (such as chocolate and blue-veined cheese) may interfere with the uptake of mIBG (depletion of granules).

Children need particular preparation. An adapted environment and staff who are expert and well trained in paediatric procedures should be available. Parents should be involved in the preparation of the child and during the scintigraphic study (assistance, sedation, etc.). For paediatric patients see *Guidelines for Radioiodinated MIBG Scintigraphy in Children* [15], which was published under the auspices of the EANM Paediatric Committee.

#### Before examination

The technologist, nurse or physician should give the patient (or parents if the patient is a child) a thorough explanation of the preparation procedure and of the scintigraphic study [19].

# Before injection

The patient should be clinically evaluated by the nuclear medicine physician who should consider any information that could be useful for the interpretation of scintigraphic images:

- · Relevant history of suspected or known primary tumour
- · Intake of possibly interfering drugs
- Absence or presence of symptoms
- Laboratory test results (plasma and urinary catecholamine dosage, carcinoembryonic antigen, 5-hydroxyindoleacetic acid, neuron-specific enolase, chromogranin A, calcitonin, etc.)
- Results of any other imaging studies (CT, MRI, ultrasonography, plain radiography)



Table 2 Drug interactions with mIBG (adapted from the Radiopharmacy Protocol of the Nuclear Medicine Department, Queen Elizabeth Hospital, Birmingham, UK)

Drug group	Approved name	Recommended withdrawal time	Mechanism of interaction <sup>a</sup>
Cardiovascular and sympathomimetic drugs			
Antiarrhythmics for ventricular arrhythmias	Amiodarone	Not practical to withdraw	1,3
Combined α/β-blocker	Labetalol	72 hours	1,3
Adrenergic neurone blockers	Bretylium	48 hours	2,3
	Guanethidine	48 hours	2,3
	Reserpine	48 hours	2,3
α-Blocker	Phenoxybenzamine (intravenous doses only)	15 days	5
Calcium channel blockers	Amlodipine	48 hours	4,5
	Diltiazem	24 hours	4,5
	Felodipine	48 hours	4,5
	Isradipine	48 hours	4,5
	Lacidipine	48 hours	4,5
	Lercanidipine	48 hours	4,5
	Nicardipine	48 hours	4,5
	Nifedipine	24 hours	4,5
	Nimodipine	24 hours	4,5
	Nisoldipine	48 hours	4,5
	Verapamil	48 hours	4,5
Inotropic sympathomimetics	Dobutamine	24 hours	3
	Dopamine	24 hours	3
	Dopexamine	24 hours	3
Vasoconstrictor sympathomimetics	Ephedrine	24 hours	1
J 1	Metaraminol	24 hours	3
	Norepinephrine	24 hours	3
	Phenylephrine	24 hours	3
$\beta_2$ stimulants (sympathomimetics)	Salbutamol	24 hours	3
, , , , , , , , , , , , , , , , , , , ,	Terbutaline	24 hours	3
	Eformoterol	24 hours	3
	Bambuterol	24 hours	3
	Fenoterol	24 hours	3
	Salmeterol	24 hours	3
Other adrenoreceptor stimulants	Orciprenaline	24 hours	3
Systemic and local nasal decongestants,	Pseudoephedrine	48 hours	3
compound cough and cold preparations	Phenylephrine	48 hours	3
	Ephedrine	24 hours	1
	Xylometazoline	24 hours	3
	Oxymetazoline	24 hours	3
Sympathomimetics for glaucoma	Brimonidine	48 hours	3
Sympathonimetics for gradeoma	Dipivefrine	48 hours	3
Neurological drugs	Біріченніс	46 flours	3
Antipsychotics (neuroleptics)	Chlorpromazine	24 hours	1
impoyenous (neurorepues)	Benperidol	48 hours	1
	Flupentixol	48 hours, or 1 month for depot	1
	Fluphenazine		
	_	24 hours, or 1 month for depot	1
	Haloperidol	48 or 1 month for depot	1
	Levomepromazine	72 hours	1
	Pericyazine	48 hours	1



Table 2 (continued)

Drug group	Approved name	Recommended withdrawal time	Mechanism of interaction <sup>a</sup>
	Perphenazine	24 hours	1
	Pimozide	72 hours	1
	Pipotiazine	1 month for depot	1
	Prochlorperazine	24 hours	1
	Promazine	24 hours	1
	Sulpiride	48 hours	1
	Thioridazine	24 hours	1
	Trifluoperazine	48 hours	1
	Zuclopenthixol	48 hours, or 1 month for depot	1
	Amisulpride	72 hours	1
	Clozapine	7 days	1
	Olanzapine	7–10 days	1
	Quetiapine	48 hours	1
	Risperidone	5 days or 1 month for depot	1
	Sertindole	15 days	1
	Zotepine	5 days	1
Sedating antihistamines	Promethazine	24 hours	1
Opioid analgesics	Tramadol	24 hours	1
Γricyclic antidepressants	Amitriptyline	48 hours	1
•	Amoxapine	48 hours	1
	Clomipramine	24 hours	1
	Dosulepin (dothiepin)	24 hours	1
	Doxepin	24 hours	1
	Imipramine	24 hours	1
	Lofepramine	48 hours	1
	Nortriptyline	24 hours	1
	Trimipramine	48 hours	1
Tricyclic-related antidepressants	Maprotiline	48 hours	1
	Mianserin	48 hours	1
	Trazolone	48 hours	1
	Venlaflaxine	48 hours	1
	Mirtazepine	8 days	1
	Reboxetine	3 days	1
CNS stimulants	Amphetamines, e.g. dexamfetamine	48 hours	3
	Atomoxetine	5 days	1
	Methylphenidate	48 hours	5
	Modafinil	72 hours	5
	Cocaine	24 hours	1
	Caffeine	24 hours	5

<sup>&</sup>lt;sup>a</sup> Mechanisms of interaction:



<sup>1:</sup> Inhibition of sodium-dependent uptake system (i.e. uptake-one inhibition)

<sup>2:</sup> Transport interference: inhibition of uptake by active transport into vesicles, i.e. inhibition of granular uptake, and competition for transport into vesicles, i.e. competition for granular uptake

<sup>3:</sup> Depletion of content from storage vesicles/granules

<sup>4:</sup> Calcium-mediated

<sup>5:</sup> Other, possible, unknown mechanisms

History of recent biopsy, surgery, chemotherapy, hormone therapy, radiation therapy.

Tracer injection, dosage and injected activity

mIBG, diluted in accordance the with manufacturer's instructions, is administered by slow intravenous injection (at least 5 minutes) into a peripheral vein. The preparation should have a high specific activity.

The activity of radiopharmaceutical to be administered should be determined taking into account the diagnostic reference levels (DRL) for radiopharmaceuticals; these are defined as "levels of activity for groups of standard-sized patients and for broadly defined types of equipment". It is expected that these levels will not be exceeded for standard procedures when good and normal practice regarding diagnostic and technical performance is applied. For the aforementioned reasons the following activities for mIBG should be considered only as a general indication, based on data in the literature and current experience. However, in every country nuclear medicine physicians should respect the DRLs and the rules stated by local laws. The injection of activities greater than local DRLs must be justified.

The activities administered to adults should be 40–80 MBq (1.2–2.2 mCi) for <sup>131</sup>I-mIBG, and 400 MBq (10.8 mCi) for <sup>123</sup>I-mIBG. The activity administered to children should be calculated on the basis of a reference dose for an adult, scaled to body weight according to the schedule proposed by the EANM Paediatric Task Group. For minimum and maximum recommended activities in children one should consult the *Guidelines for Radioiodinated MIBG Scintigraphy in Children* [15] (minimum activity 20 MBq for <sup>123</sup>I-mIBG and 35 MBq for <sup>131</sup>I-mIBG; maximum activity 400 MBq for <sup>123</sup>I-mIBG and 80 MBq for <sup>131</sup>I-mIBG).

### After injection

Patients should be encouraged to drink large volumes of fluids following mIBG injection and should void immediately prior to the study.

# Side effects

Adverse effects of mIBG (tachycardia, pallor, vomiting, abdominal pain), that are not related to allergy but to the pharmacological effects of the molecule, are very rare when slow injection is used. Injection via a central venous catheter must be avoided if possible (imaging artefacts, potential adverse effects).

**Table 3** Absorbed doses: <sup>123</sup>I-mIBG

Organ	Absorbed dose per unit activity administered (mGy/MBq)		
	Adult	15years	5years
Adrenals	0.017	0,022	0.045
Bladder	0.048	0.061	0.084
Bone surfaces	0.011	0.014	0.034
Brain	0.0047	0.0060	0.016
Breast	0.0053	0.0068	0.017
Gallbladder	0.021	0.025	0.054
Stomach	0.0084	0.011	0.030
Small Intestine	0.0084	0.011	0.030
Colon	0.0086	0.011	0.029
Heart	0.018	0.024	0.055
Kidneys	0.014	0.017	0.036
Liver	0.067	0.087	0.18
Lungs	0.016	0.023	0.049
Muscles	0.0066	0.0084	0.020
Oesophagus	0.0068	0.0088	0.021
Ovaries	0.0082	0.011	0.025
Pancreas	0.013	0.017	0.042
Red marrow	0.0064	0.0079	0.018
Skin	0.0042	0.0051	0.013
Spleen	0.020	0.028	0.066
Testes	0.0057	0.0075	0.018
Thymus	0.0068	0.0088	0.021
Thyroid	0.0056	0.0073	0.019
Uterus	0.010	0.013	0.029
Remaining organs	0.0067	0.0085	0.020
Effective dose (mSv/MBq)	0.013	0.017	0.037

### **Radiation dosimetry**

The estimated radiation absorbed doses to various organs in healthy subjects following administration of <sup>123</sup>I mIBG and <sup>131</sup>I mIBG are given in Tables 3 and 4, respectively. The data for <sup>123</sup>I mIBG are quoted from ICRP 80 and for <sup>131</sup>I mIBG are calculated with approximation from ICRP 53 by considering weighting factors from ICRP 60 [9, 11].

# Radiopharmaceutical meta-[<sup>123/131</sup> I] iodobenzylguanidine (mIBG)

mIBG is an analogue of noradrenaline and guanethidine.

*Preparation* Radioactive mIBG is usually a ready-for-use licensed radiopharmaceutical which is sold by companies. The compound is radioiodinated by isotope exchange and



Table 4 Absorbed doses: 131 I-mIBG

Organ	Absorbed dose per unit activity administered (mGy/MBq)		
	Adult	15 years	5 years
Adrenals	0,17	0.23	0.45
Bladder	0.59	0.73	1.70
Bone surfaces	0.061	0.072	0.18
Breast	0.069	0.069	0.18
Small intestine	0.074	0.091	0.24
Stomach	0.077	0.093	0.25
Upper large intestine wall	0.080	0.096	0.26
Lower large intestine wall	0.068	0.081	0.21
Heart	0.072	0.091	0.20
Kidneys	0.12	0.14	0.30
Liver	0.83	1.10	2.40
Lungs	0.19	0.28	0.60
Salivary glands	0.23	0.28	0.51
Ovaries	0.066	0.088	0.23
Pancreas	0.10	0.13	0.32
Red marrow	0.067	0.083	0.19
Spleen	0.49	0.69	1.70
Testes	0.059	0.070	0.19
Thyroid	0.050	0.065	0.18
Uterus	0.080	0.10	0.26
Other tissues	0.062	0.075	0.19
Effective dose (mSv/MBq)	0.14	0.19	0.43

distributed to nuclear medicine centres where no additional preparation is required

Quality control Extensive quality control should normally be performed on the preparation by the producer before shipping. Departments receiving mIBG should assay the product with a calibrated ionisation chamber.

A strict quality control programme for the gamma camera quality control should also be routinely performed according to the rules of each country, as stated in EANM guidelines on quality control [20].

#### **Imaging**

#### Instrumentation

Gamma camera A single (or multiple) head gamma camera with a large field of view is necessary to acquire planar and/or tomographic (SPECT) images. Fusion images with SPET/CT hybrid systems can provide improved

diagnostic accuracy. The use of modern SPECT/CT systems is highly recommended.

#### Collimator

- <sup>131</sup>I-mIBG: high-energy, parallel-hole
- 123I-mIBG: low-energy, high-resolution

However, <sup>123</sup>I decay includes a small fraction (less than 3%) of high-energy photons (346, 440, 505, 529 and 539 keV) that can scatter in the collimator or show septal penetration, both phenomena that degrade image quality when the acquisition is performed with low-energy collimators. Medium-energy collimators may thus improve image quality by reducing scatter while preserving acceptable sensitivity (i.e. without increasing acquisition time).

Given the variability in collimator characteristics and design from different manufacturers, the choice of collimator to provide the best image quality for <sup>123</sup>I-mIBG imaging should therefore be left to the individual nuclear medicine department.

Image acquisition

# Timing

Scanning with <sup>131</sup>I-mIBG is performed 1 and 2 days after injection and can be repeated on day 3 or later. Scanning with <sup>123</sup>I-mIBG is performed between 20 and 24 h after injection. Selected delayed images (never later than day 2) may be useful in the event of equivocal findings on day 1.

#### Views

Whole-body imaging can be performed with additional limited-field images or spot images. Limited-field or spot images are recommended especially in paediatric patients. The patient should be placed in the supine position.

- <sup>131</sup>I-mIBG: total body scan (speed 4 cm/s) or both anterior and posterior limited-field or static spot views (>150 kcounts) of the head, neck, chest, abdomen, pelvis, and upper and lower extremities.
- 123I-mIBG: total body scan (speed 5 cm/s) or both anterior and posterior limited-field or static spot views (about 500 kcounts or 10 min acquisition) of the head, neck, chest, abdomen, pelvis, and upper and lower extremities. In neuroblastoma patients for head imaging both anteroposterior and lateral views are recommended. In order to reduce acquisition time, for the upper and lower limbs, spot views, 75–100 kcounts may be sufficient.

Spot views are often superior to whole-body scans in contrast and resolution, especially in low count regions, and are



therefore preferable in young children (who may also better bear this examination, longer in total time, but with interruptions). However, the relative uptake intensity in organs and lesions is more accurately depicted in whole-body images.

It is recommended that the examination be started with abdomen/pelvis spot views when performing multiple spot views of the body.

#### Image parameters

A pixel size of about 2 mm requires a 256×256 matrix or a 128×128 matrix with zoom. For quantification, different levels of approximation can be adopted to correct for attenuation. The basic method of geometric mean between-conjugate views can be improved using a standard source phantom-based method.

# Optional images

Single-photon emission tomography (SPECT) can improve diagnostic accuracy. SPECT is useful mainly in cases where uncertainty exists regarding the localization and interpretation of the tracer uptake:

- SPECT can improve characterization of small lesions (soft-tissue metastases and residual tumour uptake) that may not be evident on planar images, especially if areas of high physiological (i.e. liver, bladder) or pathological (i.e. primary tumour) uptake are superimposed.
- SPECT can help distinguishing between soft-tissue and skeletal lesions, especially in the spine (that is fundamental in tumour grading).
- SPECT can facilitate the comparison with anatomical imaging: the integration of anatomical and scintigraphic imaging is essential in clinical practice in order to interpret and identify the topographic location and the nature of some doubtful lesions. For these reasons the superimposition, fusion or coregistration of nuclear medicine with CT or MR anatomical images have a significant impact on the diagnostic accuracy. This is particularly true in the context of the growing availability of hybrid SPECT/CT [21].

Thus, whenever possible, SPECT should performed, even if in young children sedation is required. Acquisition parameters depend on the equipment available and the radioisotope used. Ideally, SPECT should cover the pelvis, abdomen and thorax.

Generally, the SPECT protocol consists of 120 projections, in steps of 3°, in continuous or step and shoot mode, 25–35 s per step. Data are acquired on a 128x128 matrix. In non-cooperative patients, it is possible to reduce acquisition time using steps of 6°, or a 64x64 matrix with shorter time per frame [22, 23]. In SPECT/CT imaging the CT image

should be acquired with high resolution in order to provide a better characterization of the anatomical surroundings. These images are also important for dosimetry calculations (uptake and size of the tumour).

# Image processing

No particular processing procedure is needed for planar images. In case of SPECT images the different types of gamma camera and software available should be taken into account. The processing parameters should be carefully chosen to optimize image quality. Iterative reconstruction with a low-pass postfilter often provides better images than filtered back-projection. Any reporting should clearly state the methodology adopted for image processing and quantification.

# Interpretation

To evaluate mIBG scintigraphy images the following should be taken into account:

- Clinical issue raised in the request for mIBG scintigraphy.
- Clinical history of the patient.
- Presence of symptoms or syndromes.
- Topographical localization of the uptake according to other imaging data.
- Uptake in nonphysiological areas (this is suspicious for a neuroendocrine tumour or metastasis).
- Intensity and features of the tracer uptake (mIBG uptake may be observed both in benign and malignant tumours).
- Clinical correlation with any other data from previous clinical, biochemical and morphological examinations.
- Causes of false-negative results (lesion size, tumour biology, physiological uptake masking cancer lesions, pharmaceutical interference, etc.).
- Causes of false-positive results (artefacts, uptake due to physiological processes, benign uptake, etc.).

# Physiological distribution of mIBG

The uptake of radiolabelled mIBG in different organs depends on catecholamine excretion and/or adrenergic innervation. After intravenous injection approximately 50% of the administered radioactivity appears in the urine by 24 h, and 70–90% of the residual activity is recovered within 48 h. Since mIBG is excreted in the urine, the bladder and urinary tract show intense activity. mIBG is normally taken up mainly by the liver; lower uptake levels are seen in the spleen, lungs, salivary glands, skeletal muscles and myocardium. Normal adrenal glands are usually not seen, but faint uptake may be visible 48–72 h after injection in up to 15% of patients when using <sup>131</sup>I-mIBG.



However, normal adrenal glands can be visualized in up to 75% of patients using <sup>123</sup>I-mIBG [24, 25]. mIBG may accumulate to variable degrees in the nasal mucosa, lungs, gallbladder, colon and uterus. Free iodine in the bloodstream may cause some uptake in the digestive system and in the thyroid (if not properly blocked). No skeletal uptake should be seen. Extremities show only slight muscular activity.

In children, uptake in brown fat is usually quite symmetrical along the edge of the trapezius muscles [26]. However, it is also seen over the top of each lung, and along either side of the spine to the level of the diaphragm in children and in adults [1].

# Pathological uptake

mIBG soft-tissue uptake is observed in primary tumour and in metastatic sites including lymph nodes, liver, bone and bone marrow. Increased uptake in the skeleton (focal or diffuse) is indicative of bone marrow involvement and/or skeletal metastases.

#### Sources of error

Sources of error include the following [27, 28]:

- Clinical and biochemical findings that are unknown or have not been considered.
- Insufficient knowledge of physiological mIBG biodistribution and kinetics.
- Small lesions, below the resolution of scintigraphy.
- Incorrect patient preparation (e.g. pelvic views cannot be correctly interpreted if the patient has not voided before the acquisition).
- Lesions close to the areas of high physiological or pathological uptake.
- Tumour lesions that do not take up mIBG (e.g. changes in differentiation, necrosis, interfering drugs, etc.).
- Patient motion (mainly in children).
- Increased diffuse physiological uptake (hyperplastic adrenal gland after contralateral adrenalectomy).
- Increased focal physiological uptakes (mainly in the urinary tract or bowel).
- Thyroid activity (if thyroid blockade is not adequate).
- Urine contamination or any other external contamination (salivary secretion).

#### Reporting

The nuclear medicine physician should record all information regarding the patient, type of examination, date, radiopharmaceutical (administered activity and route), concise patient history, all correlated data from previous diagnostic studies, and the clinical question.

The report to the referring physician should describe:

- Whether the distribution of mIBG is physiological or not.
- All abnormal areas of uptake (intensity, number and site; if necessary, retention of mIBG over time).
- Comparative analysis: the findings should be related to any previous information or results from other clinical or instrumental examinations.
- Interpretation: a clear diagnosis of malignant lesions should be made if possible, accompanied by a differential diagnosis when appropriate.
- Comments on factors that may limit the accuracy of scintigraphy are sometimes important (lesion size, artefacts, interfering drugs, etc.).

If an additional diagnostic examination or adequate follow-up are required to obtain a definitive diagnosis, this must be recommended.

#### Standardized form

In order to evaluate the prognosis at diagnosis and to quantify treatment response in neuroblastoma, different scoring systems have been proposed [29–32].

#### Issues requiring further clarification

Radiolabelled mIBG and pentetreotide can be used to visualize different neuroendocrine tumours. In some of these tumours both modalities show a high diagnostic accuracy. Further investigations are needed to accurately define the clinical indications for the single studies. This evaluation should be based on diagnostic efficacy, costs, and clinical impact on patient management [33, 34].

# Other imaging modalities

FDG PET visualizes some neuroendocrine tumours. However, the FDG uptake is satisfactory only in cancers with high metabolic and proliferative rates. Several falsenegative results have been reported in well-differentiated neoplasms [35]. In neuroblastoma, FDG PET has been studied in comparison with <sup>123</sup>I-mIBG. <sup>123</sup>I-mIBG was found to be more sensitive for bone localization, whereas FDG PET seemed to be more reliable for soft-tissue lesions [36]. These approaches showed poor concordance, therefore they could be used as complementary, although no definitive data are available [36–39].



Some studies have investigated tumours known to be mIBG avid with PET radiopharmaceuticals including <sup>124</sup>I-mIBG, <sup>18</sup>F-L-DOPA, <sup>18</sup>F-dopamine [40, 41] and <sup>68</sup>Ga-DOTA peptides. The reported data are too limited to draw any clear conclusions as to their possible use, although there is a strong rationale to forecast a future role for these radiopharmaceuticals in clinical practice.

#### References

- Nakajo M, Shapiro B, Copp J, et al. The normal and abnormal distribution of the adrenomedullary imaging agent m-I123iodobenzylguanidine (I-123 MIBG) in man: evaluation by scintigraphy. J Nucl Med 1983;24:672–82.
- Rubello D, Bui C, Casara D. Functional scintigraphy of the adrenal gland. Eur J Endocrinol 2002;147:13–28.
- Leung A, Shapiro B, Hattner R, et al. The specificity of radioiodinated MIBG for neural crest tumors in childhood. J Nucl Med 1997;38:1352–7.
- Sisson JC, Shulkin BL. Nuclear medicine imaging of pheochromocytoma and neuroblastoma. Q J Nucl Med 1999;43:217–23.
- Shapiro B, Gross MD. Radiochemistry, biochemistry, and kinetics of 131I-metaiodobenzylguanidine (MIBG) and 123I-MIBG: clinical implications of the use of 123I-MIBG. Med Pediatr Oncol 1987;15:170–7.
- Bombardieri E, Maccauro M, De Deckere E, et al. Nuclear medicine imaging of neuroendocrine tumours. Ann Oncol 2001;12:S51–61.
- Troncone L, Rufini V. Radiolabeled metaiodobenzylguanidine in the diagnosis of neural crest tumors. In: Murray IPC, Ell PJ, editors. Nuclear medicine in clinical diagnosis and treatment. Edinburgh: Churchill Livingstone; 1998. p. 843–57.
- Staalman CR, Hoefnagel CA. Imaging of neuroblastomas and metastasis. In: Brodeur GM, Sawada T, Tsuchida Y, Voute PA, editors. neuroblastoma. Amsterdam: Elsevier; 2000. p. 303–29.
- International Commission on Radiological Protection. Publication 80: Radiation dose to patients from radiopharmaceuticals. Annals of the ICRP, vol. 28. Oxford: Pergamon Press; 1998. p. 3.
- Stabin MG, Gelfand MJ. Dosimetry of pediatric nuclear medicine procedures. Q J Nucl Med 1998;42:93–112.
- International Commission on Radiological Protection. Publication 53: Radiation dose to patients from radiopharmaceuticals. Annals of the ICRP, vol. 18. Oxford: Pergamon Press; 1987. p. 1–4.
- Boubaker A, Bischof Delaloye A. Nuclear medicine procedures and neuroblastoma in childhood. Their value in the diagnosis, staging and assessment of response to therapy. Q J Nucl Med 2003;47:31–40.
- Perel Y, Conway J, Kletzel M, et al. Clinical impact and prognostic value of metaiodobenzylguanidine imaging in children with metastatic neuroblastoma. J Pediatr Hematol Oncol 1999;21:13–8.
- 14. Wafelman AR, Hoefnagel CA, Maes RA, et al. Radioiodinated metaiodobenzylguanidine: a review of its biodistribution and pharmacokinetics, drug interaction, cytotoxicity and dosimetry. Eur J Nucl Med 1994;21:545–59.
- Olivier P, Colarinha P, Fettich J, et al. Guidelines for radioiodinated MIBG scintigraphy in children. Eur J Nucl Med Mol Imaging 2003;30:B45–50.
- Lassmann M, Biassoni L, Monsieurs M, Franzius C, Jacobs F, EANM Dosimetry and Paediatrics Committees. The new EANM paediatric dosage card. Eur J Nucl Med Mol Imaging 2007;34:796–8.
- Solanki KK, Bomanji J, Moyes J, et al. A pharmacological guide to medicines which interfere with the biodistribution of radiolabelled

- meta-iodobenzylguanidine (MIBG). Nucl Med Commun 1992;13:513-21.
- Khafagi FA, Shapiro B, Fig LM, et al. Labetalol reduces iodine-131-MIBG uptake by pheochromocytoma and normal tissues. J Nucl Med 1989;30:481–9.
- Giammarile F, Boneu A, Edeline V, et al. Guide de réalisation de la scintigraphie à la meta-iodobenzylguanidine (MIBG) en oncologie pédiatrique. Med Nucl 2000;24:35–41.
- Sokole EB, Plachcinska A, Britten A. Routine quality control recommendations for nuclear medicine instrumentation. Eur J Nucl Med Mol Imaging 2010;37:662–71.
- 21. Meyer-Rochow GY, Schembri GP, Benn DE, Sywak MS, Delbridge LW, Robinson BG, et al. The utility of metaiodobenzylguanidine single photon emission computed tomography/ computed tomography (mIBG SPECT/CT) for the diagnosis of pheochromocytoma. Ann Surg Oncol 2010;17:392–400.
- Rufini V, Fisher GA, Shulkin BL, et al. Iodine-123-MIBG imaging of neuroblastoma: utility of SPECT and delayed imaging. J Nucl Med 1996;37:1464–8.
- Rufini V, Giordano A, Di Giuda D, et al. 123MIBG scintigraphy in neuroblastoma: a comparison between planar and SPECT imaging. Q J Nucl Med 1995;4:25–8.
- Lynn MD, Shapiro B, Sisson JC, et al. Portrayal of pheochromocytoma and normal human adrenal medulla by m-[123I]iodoben-zylguanidine: concise communication. J Nucl Med 1984;25 (4):436–40.
- Furuta N, Kiyota H, Yoshigoe F, Hasegawa N, Ohishi Y. Diagnosis of pheochromocytoma using [123I]-compared with [131I]-metaiodobenzylguanidine scintigraphy. Int J Urol 1999;6(3):119–24.
- Okuyama C, Sakane N, Yoshida T, Shima K, Kurosawa H, Kumamoto K, et al. (123)I- or (125)I-metaiodobenzylguanidine visualization of brown adipose tissue. J Nucl Med 2002;43(9):1234–40.
- Peggi L, Liberti E, Pansini G, et al. Pitfalls in scintigraphic detection of neuroendocrine tumors. Eur J Nucl Med 1992;19:214

  –8.
- Gordon I, Peters AM, Gutman A, et al. Skeletal assessment in neuroblastoma – the pitfalls of iodine-123-MIBG scans. J Nucl Med 1990:31:129–34
- 29. Ady N, Zucker JM, Asselain B, Edeline V, Bonnin F, Michon J, et al. A new 123I-MIBG whole body scan scoring method application to the prediction of the response of metastases to induction chemotherapy in stage IV neuroblastoma. Eur J Cancer 1995;31A(2):256–61.
- Suc A, Lumbroso J, Rubie H, Hattchouel JM, Boneu A, Rodary C, et al. Metastatic neuroblastoma in children older than one year: prognostic significance of the initial metaiodobenzylguanidine scan and proposal for a scoring system. Cancer 1996;77(4):805–11.
- 31. Katzenstein HM, Cohn SL, Shore RM, Bardo DM, Haut PR, Olszewski M, et al. Scintigraphic response by 123I-metaiodobenzylguanidine scan correlates with event-free survival in high-risk neuroblastoma. J Clin Oncol 2004;22(19):3909–15.
- 32. Messina JA, Cheng SC, Franc BL, Charron M, Shulkin B, To B, et al. Evaluation of semi-quantitative scoring system for meta-iodobenzylguanidine (mIBG) scans in patients with relapsed neuroblastoma. Pediatr Blood Cancer 2006;47(7):865–74.
- Taal BG, Hoefnagel CA, Valdes Olmos, et al. Combined diagnostic imaging with 131I-MIBG and 111In-pentetreotide in carcinoid tumours. Eur J Cancer 1996;32:1924–32.
- 34. Zuetenhorst JM, Hoefnagel CA, Boot H, et al. Evaluation of (111) In-pentetreotide, (131)I-MIBG and bone scintigraphy in the detection and clinical management of bone metastases in carcinoid disease. Nucl Med Commun 2002;23:735–41.
- 35. Adams S, Baum R, Rink T, et al. Limited value of fluorine-18fluoodeoxyglucose PET for the imaging of neuroendocrine tumours. Eur J Nucl Med 1998;25:79–83.
- Taggart DR, Han MM, Quach A, Groshen S, Ye W, Villablanca JG, et al. Comparison of iodine-123 metaiodobenzylguanidine



- (mIBG) scan and [18F]FDG positron emission tomography to evaluate response after iodine-131 mIBG therapy for relapsed neuroblastoma. J Clin Oncol 2009;27:5343–49.
- 37. Kushner BH, Yeung HW, Larson SM, Kramer K, Cheung NK. Extending positron emission tomography scan utility to high-risk neuroblastoma: fluorine-18 fluorodeoxyglucose (FDG) positron emission tomography as sole imaging modality in follow-up of patients. J Clin Oncol 2001;19: 3397–405.
- 38. Sharp SE, Shulkin BL, Gelfand MJ, Salisbury S. 123I-mIBG versus 18F-FDG in neuroblastoma: which is better, or which can be eliminated? J Nucl Med 2010;51:331.
- Sharp SE, Shulkin BL, Gelfand MJ, Salisbury S, Furman WL.
   123I-mIBG scintigraphy and 18F-FDG PET in neuroblastoma. J Nucl Med 2009;50:1237–43.
- 40. Timmers HJLM, Chen CC, Carrasquillo JA, Whatley M, Ling A, Havekes B, et al. Comparison of 18F-fluoro-l-DOPA, 18F-fluorodeoxyglucose, and 18F-fluorodopamine PET and 123I-mIBG scintigraphy in the localization of pheochromocytoma and paraganglioma. J Clin Endocrinol Metab 2009;94:4757–67.
- Ott RJ, Tait D, Flower MA, Babich JW, Lambrecht RM. Treatment planning for 131I-mIBG radiotherapy of neural crest tumours using 124I-mIBG positron emission tomography. Br J Radiol 1992;65:787–91.

